



PATIENT

Romeo Naffin

SPECIES

Canine

BREED

Poodle Mix

SEX

Male

AGE

WEIGHT

25.5 kg

INTERPRETED BY

Remo Lobetti, BVSc,
MMedVet (Med),
PhD, Dipl. ECVIM

**IMAGING
PERFORMED BY**

Seth Mitchell DVM

HOSPITAL NAME

Treasure Coast
Animal Emergency

REFERRING VET

Dr Cail

INVOICE

302974

DATE

5/18/22

PRESENTING CLINICAL SIGNS

History: Anorexia past 5 days.

Physical Examination: N/A.

Urinalysis: N/A.

CBC: N/A.

Serum Biochemistry: N/A.

Radiographic Findings: N/A.

ULTRASONOGRAPHIC EXAMINATION OF THE ABDOMEN

Urinary System

Full urinary bladder with a normal thickness and appearance of the wall. Normal anechoic urine with no sediment or uroliths evident.

Normal trigone area, proximal urethra (0.4 cm), and iliac blood vessels.

Normal iliac lymph nodes. Ureters not visualized.

Normal renal size (left 6.9 cm, right 6.8 cm), echogenic appearance, cortico-medullary differentiation, pelvis, and capsule.

Reproductive System

Prostamegaly (4.5 cm) with a diffuse hyperechogenic appearance, smooth capsule, and normal appearance of the peri-prostatic tissue.

Adrenal Glands

Normal shape, echogenic appearance, size, and position. Left 0.36 cm, right 0.36 cm.

Spleen

Normal size and echogenic appearance. Smooth homogenous parenchyma, smooth curvilinear capsule, and normal vasculature. No evidence of inflammatory, neoplastic, infarction, or infiltrative changes noted.

Liver

Normal size, echogenic appearance, and portal markings. No nodules or masses evident. Small gall bladder containing normal anechoic bile. Normal thickness and appearance of the gall bladder wall. Normal bile duct.



PATIENT

Romeo Naffin

SPECIES

Canine

BREED

Poodle Mix

SEX

Male

AGE

WEIGHT

25.5 kg

INTERPRETED BY

Remo Lobetti, BVSc,
MMedVet (Med),
PhD, Dipl. ECVIM

**IMAGING
PERFORMED BY**

Seth Mitchell DVM

HOSPITAL NAME

Treasure Coast
Animal Emergency

REFERRING VET

Dr Cail

INVOICE

302974

DATE

5/18/22

Gastrointestinal

Normal appearance of the gastro-esophageal junction, stomach, duodenum, small intestine, and ileo-cecal junction with no loss of layering, normal wall thickness and peristalsis, and no distension of the lumen. Thickening of the colon (0.4 cm) but with no loss of layering or distension of the lumen.

Pancreas

Normal size and echogenic appearance. Regular capsule. Normal echogenic appearance of the mesentery and fat surrounding the pancreas.

Free Abdomen

Normal mesenteric lymph nodes (0.8 cm).

No ascites.

ULTRASONOGRAPHIC FINDINGS

Primary findings:

- Colitis.
- Prostategaly.

Secondary findings:

- None.

INTERPRETATION OF THE FINDINGS & FURTHER RECOMMENDATIONS

Etiologies for the colitis would be bacterial, helminths, granulomatous disease, inflammatory bowel disease, dietary hypersensitivity, and emerging neoplasia.

The appearance of the prostate is typical for benign prostatic hyperplasia.

Further assessment would be fecal analysis, serum biochemistry, and possibly colonoscopy with biopsies.

Specific therapy would be dependent on an etiological diagnosis. Symptomatic therapy would be novel protein/hypoallergenic diet, course of fenbendazole, and possibly sulfasalazine or olsalazine.



PATIENT

Romeo Naffin

SPECIES

Canine

BREED

Poodle Mix

SEX

Male

AGE

WEIGHT

25.5 kg

IMAGES

Colon



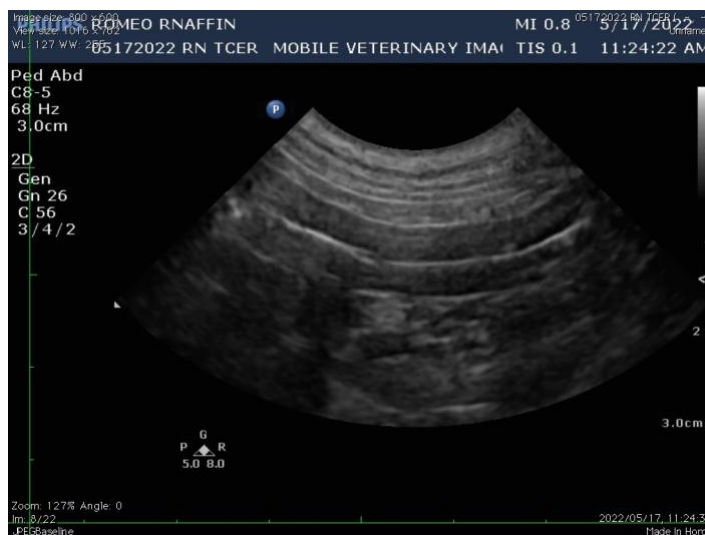

Prostate



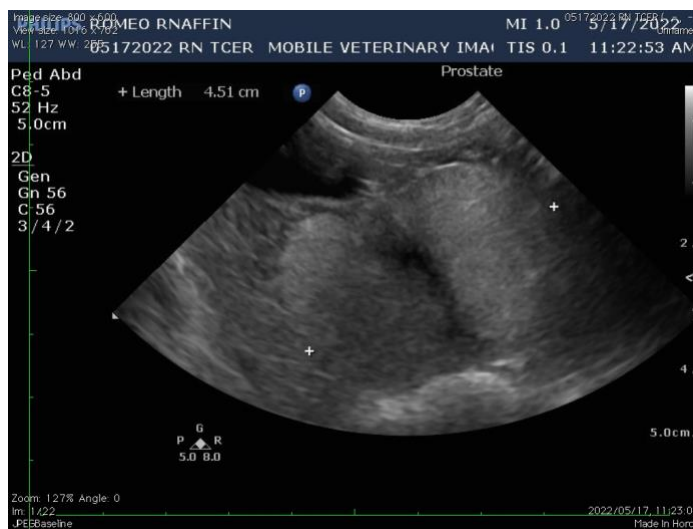

INTERPRETED BY

Remo Lobetti, BVSc,
 MMedVet (Med),
 PhD, Dipl. ECVIM

IMAGING PERFORMED BY

Seth Mitchell DVM

HOSPITAL NAME

Treasure Coast
 Animal Emergency

REFERRING VET

Dr Caill

INVOICE

302974

DATE

5/18/22

The information and recommendations provided are based on the images presented by the referring veterinarian. No evaluation can be communicated regarding pathology that was not visible in the image/video clips provided.

Thank you for this referral. If the clinical or image interpretation does not parallel your findings or if I can be of any further assistance please contact me.

Remo Lobetti, BVSc, MMedVet (Med), PhD, Dipl. ECVIM (Internal Medicine)
 rlobetti@mweb.co.za